

### EUS FNA needles

	EUS-TA					
EUS-FNA/FNB	EUS-FNA  Various kinds of needles are commercially available	EUS-FNB				
		1st-generation	2nd-generation		3rd-generation	
		Tru-cut needle (Quick-Core)	Reverse bevel needle (ProCore)	Fork-tip needle (SharkCore)	Franseen needle (Acquire)	Forward-facing bevel needle (ProCore)
Corporation		Coak Endoscopy	Cook Endoscopy	Medtronic	Boston Scientific	Cook Endoscopy
Avallable needle size	19 ~ 25-gauge	19-gauge	19, 22, 25-gauge	19, 22, 25-gauge	22, 25-gauge	20-gauge
					No.	
				-	The state of the s	

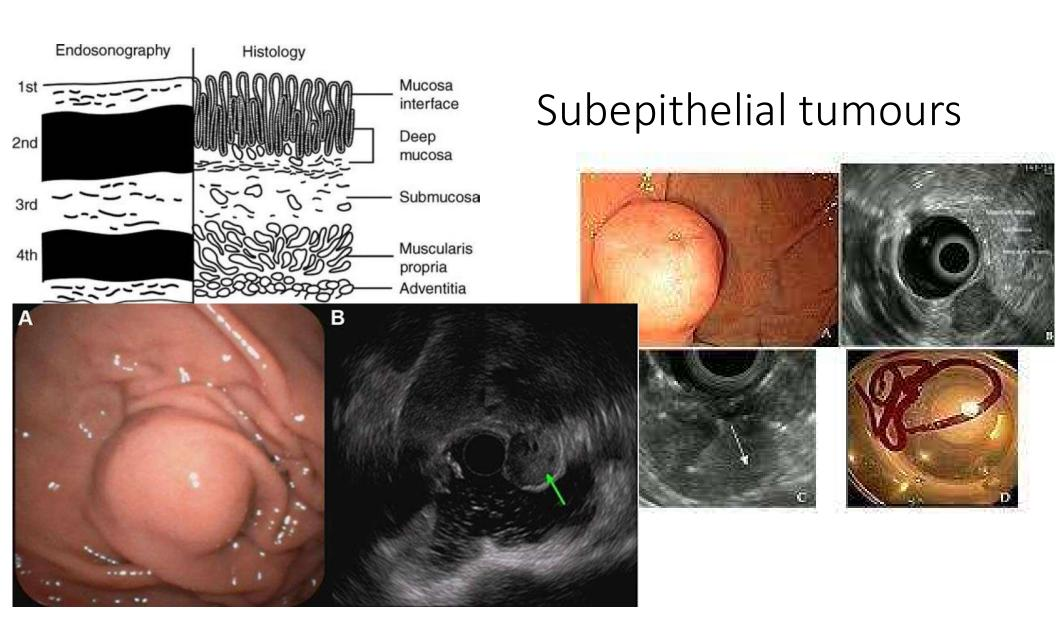

#### Pancreatic lesion FNAC

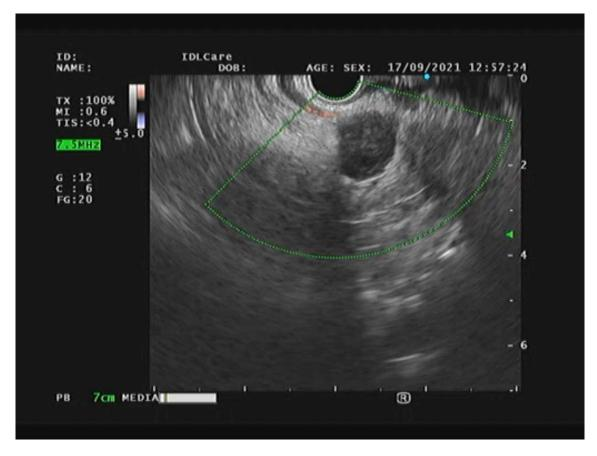

## Therapeutic indications

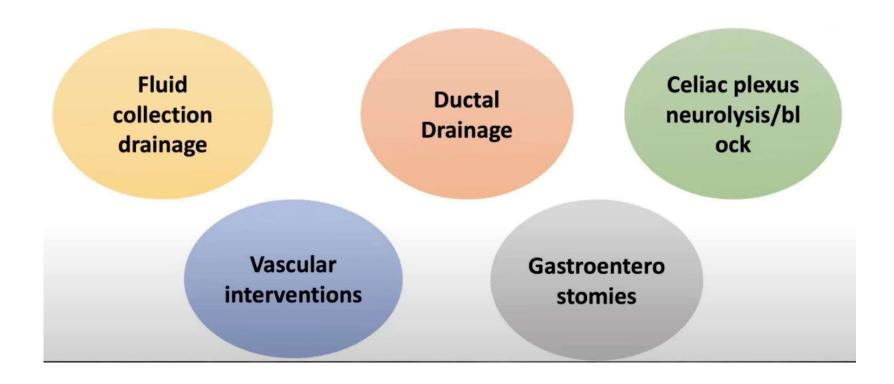

### Lumen apposing metal stents (LAMS)

- Axios stent
- Spaxus
- NAGI (Partial lumen apposing)

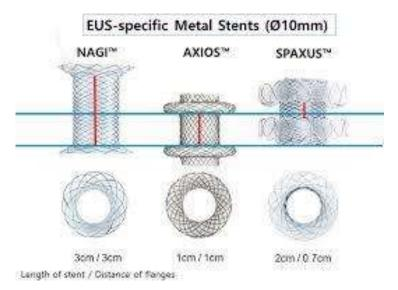



Pseudocyst drainage

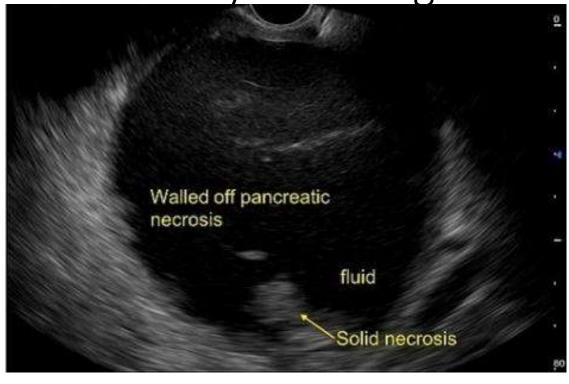

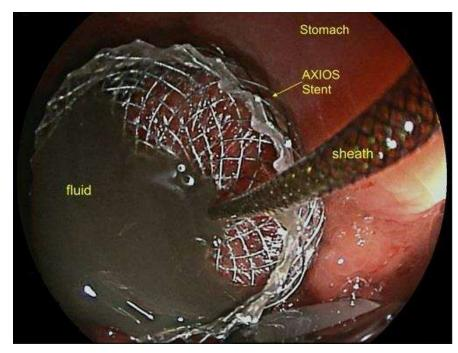

# Gastrojejunostomy

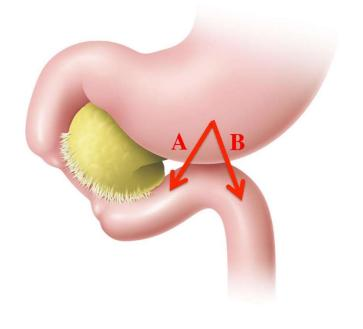

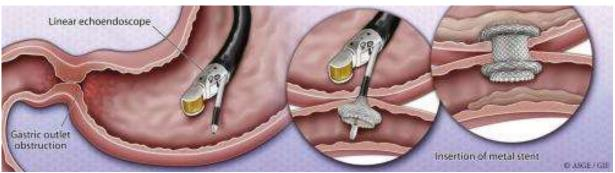

## EUS guided biliary drainage

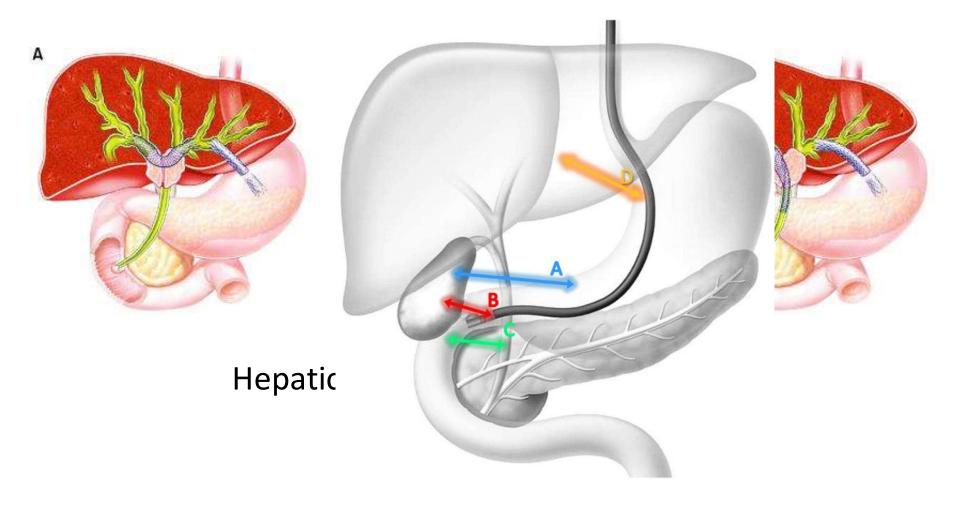

## Gastric Variceal coiling

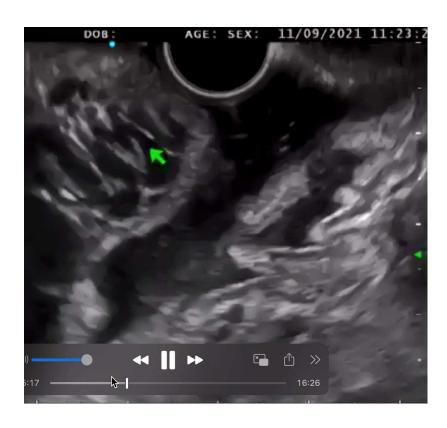

#### **Adverse** events

- Diagnostic EUS: safe procedure
- Complications are just like any routine diagnostic endoscopic procedure:
  - Perforation
  - Bleeding
  - Need for surgery

#### • Therapeutic procedures:

Biliary drainage :15-30%

Cystogastrostomy: 10-15%

Gastroenterostomies: 12-20%

#### Case discussion 1

- 65 year old lady
- Recurrent episodes of abdominal pain since 6 weeks.
- Epigastric, lasts 2-3 hours, non colicky, sometimes intense pain.
- No radiation to back.